

Understanding the Role of Rituximab in ANCA GN: Regressing toward the Mean

William F. Pendergraft III and Ronald J. Falk

University of North Carolina Kidney Center, Division of Nephrology and Hypertension, Department of Medicine, School of Medicine, University of North Carolina, Chapel Hill, North Carolina

J Am Soc Nephrol 26: ●●●–●●●, 2014.

doi: 10.1681/ASN.2014100997

Who in their right mind could argue? It made complete pathogenetic sense that remission induction could be accomplished by rituximab-induced depletion of circulating peripheral CD20-positive B cells in patients with ANCA vasculitis. ANCAs are bioindicators of inflammatory autoimmune conditions affecting small vessels, namely granulomatosis with polyangiitis (GPA), microscopic polyangiitis (MPA), and eosinophilic GPA. Since the initial discovery of ANCAs directed against myeloperoxidase (MPO) and/or proteinase 3, there has been an explosion of insight into pathogenetic disease mechanisms that has directly led to novel therapeutic inroads.¹ For example, ANCAs bind to and activate circulating neutrophils, thereby resulting in vascular inflammation, and the murine model of MPO-ANCA vasculitis revealed that ANCAs are necessary and sufficient to cause and perpetuate disease.^{2,3} As with the use of plasma exchange to physically remove offending ANCAs, this compendium of data made a very strong case from a pathogenetic standpoint that the use of rituximab to deplete peripheral B cells would be beneficial. Furthermore, maintenance of this effect could be long lasting. In other words, ridding the inflammatory milieu of the etiologic stimulant could melt disease. It should be noted that this rituximab-induced melting is not instantaneous—it takes time. Rituximab is unable to deplete plasmablasts and plasma cells, because these cells do not harbor CD20 on their cell surface and are known to reside outside of the circulation; thus, ANCA titers fall slowly over time in individuals treated with rituximab.^{4–6} Unfortunately, kidney involvement is exceedingly common in GPA and MPA and typified by pauci-immune, necrotizing, and crescentic GN. The degree and duration of kidney involvement before treatment portend a worse prognosis,

suggesting that glomeruli suffer until ANCAs are removed for good.⁷

It came as no surprise that both patients with ANCA vasculitis and their health care providers were enthusiastic about the promise of using rituximab to induce remission. Soon after the use of rituximab in case reports and series, the results of the Rituximab for ANCA-Associated Vasculitis (RAVE) Trial revealed that induction of remission using concomitant rituximab and corticosteroids was noninferior to oral cyclophosphamide and corticosteroids followed by azathioprine at the 6-month mark in patients with newly diagnosed or relapsing disease.⁴ Notably, subjects were excluded from the trial if they had an entry creatinine >4.0 mg/dl, alveolar hemorrhage requiring mechanical ventilation, and/or previous exposure to plasma exchange or cyclophosphamide within the past 3 or 4 months. Complete remission was similarly achieved in both groups at 6 months (61% versus 63% in the rituximab and cyclophosphamide groups, respectively), and roughly 75% of patients in both groups achieved complete remission before the 18-month mark. Moreover, time from complete remission to relapse was not significantly different between the two groups. The 18-month follow-up results showed that the efficacy of a single induction dosing regimen of rituximab in the presence of corticosteroids was as effective as the alternative immunosuppressive regimen and significantly superior at 6 and 12 months (P value = 0.01 and P value = 0.009, respectively) in patients with relapsing disease at baseline.⁵ Unfortunately, a sustained remission rate in either arm of <40% was truly disappointing, especially given the reported higher remission rates in prior trials of similar duration.^{8,9}

We must put these findings into the context of important messages that arose from the contemporary Rituximab Versus Cyclophosphamide in ANCA-Associated Vasculitis (RITUXVAS) Trial, which compared rituximab, corticosteroids, and two intravenous cyclophosphamide pulses (administered at weeks 0 and 2) with corticosteroids and 3–6 months of intravenous cyclophosphamide followed by azathioprine in patients with newly diagnosed ANCA vasculitis who had kidney involvement.⁶ Participants had more severe kidney involvement (median eGFRs of 20 and 12 ml/min per 1.73 m² in the rituximab and control groups, respectively) than their RAVE Trial counterparts at baseline. Sustained remission at the 12-month mark, defined as Birmingham Vasculitis Activity Score = 0 for 6 months or more, was achieved in 25 (76%) participants in the rituximab group and 9 (82%) participants in the control group (P = 0.68). Overall, the treatment regimen using rituximab was not superior. The take-home message at the end of the day in 2010 from both of these trials was that rituximab was equivalent to its comparator; it was not better, and it was not worse.

Published online ahead of print. Publication date available at www.jasn.org.

Correspondence: Dr. Ronald J. Falk, University of North Carolina Kidney Center, Room 7024, Burnett-Womack Building, Campus Box 7155, Chapel Hill, NC 27599-7155. Email: ronald_falk@med.unc.edu

Copyright © 2014 by the American Society of Nephrology

What is the role of rituximab in the treatment of ANCA vasculitis? Rituximab can work to induce remission in patients with mild to moderate kidney involvement, but we must still remember that it is equivalent to cyclophosphamide. The notion that we can relegate patients with a serum creatinine ≤ 4.0 mg/dl to receive rituximab and corticosteroids is useful for clinical trial purposes, but it is inappropriate for practicing clinicians to apply this metric in real-world settings. For example, the rapidity with which eGFR declines at or near presentation, regardless of the actual value, is a guidepost that many seasoned clinicians would use to provide aggressive immunosuppression beyond rituximab. Even more importantly, we should not use rituximab, because we think it is a kinder and gentler immunosuppressant. The numbers of total adverse events (2051 and 2819 adverse events by 6 and 18 months, respectively), serious adverse events, and non-disease related adverse events were similar in both arms of the RAVE Trial.^{4,5} Interestingly, this similarity in adverse events was also observed in the RITUXVAS Trial.⁶ We must conclude, using results from well conducted clinical trials in the field, that the adverse event profile for rituximab- or cyclophosphamide-based remission induction regimens is no different. These similarities in adverse events seem perplexing given that rituximab specifically depletes only CD20-positive B cells from the circulation, whereas cyclophosphamide, an alkylating agent that crosslinks DNA strands, thereby decreasing DNA synthesis, casts a much larger and less specific cytotoxic net. Additionally, we must also remember that the long-term safety of rituximab use in humans is limited compared with that of cyclophosphamide.

If rituximab is not better or safer and may take longer to work, what is the best and most durable remission induction therapy for patients with severe ANCA GN? For now, we must rely on the outcomes of the RITUXVAS Trial and trust that patients with severe ANCA GN (defined as those patients with kidney involvement whose eGFR is severely reduced and/or rapidly worsening) should receive corticosteroids and cyclophosphamide at a minimum. In addition, short-term outcomes data from the MEPEX Trial suggest that any patient with severe kidney involvement (defined in the trial as a serum creatinine > 5.8 mg/dl) could benefit from the addition of plasma exchange to their induction regimen. End stage kidney disease-free survival was significantly improved at the 3-month mark in the participants of the MEPEX Trial who received seven plasma exchanges versus 3000 mg intravenous methylprednisolone (69% versus 49%, respectively; $P=0.02$) in addition to oral cyclophosphamide and prednisone.¹⁰ Unfortunately, this benefit did not persist over time¹¹; however, the most recent meta-analysis of plasma exchange for ANCA GN suggested that this intervention may

decrease end stage kidney disease or death.¹² The Plasma Exchange and Glucocorticoid Dosing in the Treatment of Anti-neutrophil Cytoplasmic Autoantibody-Associated Vasculitis Trial is now underway in an attempt to solidly answer this question (clinicaltrials.gov identifier NCT00987389). With these published data in hand, we propose the following treatment algorithm for the management of patients with severe ANCA GN (Figure 1).

Ultimately, remission induction with oral or intravenous cyclophosphamide and corticosteroids followed by rituximab to maintain remission might be the right approach for severe disease. Two recent retrospective series provide evidence for this latter regimen, and we eagerly await the results of the Maintenance of Remission Using Rituximab in Systemic ANCA-Associated Vasculitis Trial (clinicaltrials.gov identifier NCT00748644) and the Rituximab Versus Azathioprine as Remission Maintenance Therapy in ANCA Vasculitis Trial (clinicaltrials.gov identifier NCT01697267).^{13,14} We should also closely examine whether immunosuppression could be stopped indefinitely in select individuals who are in long-term remission.

In this issue of *JASN*, we have a good example of the use of rituximab for ANCA vasculitis with mild to moderate kidney involvement.¹⁵ A *post hoc* analysis of the RAVE Trial outcomes after 18 months was conducted among 102 (52%) evenly divided participants who had kidney involvement. The majority of this subset also had GPA ($n=68$; 67%) and was proteinase 3 ANCA-positive ($n=58$; 57%). Outcomes of patients with either biopsy-proven ANCA GN or clinically diagnosed kidney involvement were similar; however, it should be noted that kidney involvement was biopsy-proven in only 45 (44%) participants.

How can we do better? These prior experiences tell us that there is still room in the field for novel agents. Until a clinical trial is conducted to identify the best induction regimen for severe ANCA GN, including one in which an adequate number of patients with MPA and/or MPO ANCA seropositivity are

Remission induction regimen for ANCA glomerulonephritis

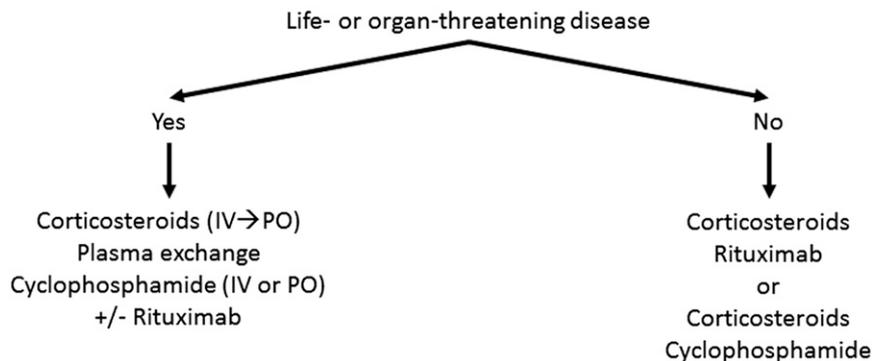

Figure 1. Algorithm to determine appropriate remission induction regimen for ANCA glomerulonephritis based on disease severity. IV, intravenous; PO, oral.

enrolled, it is likely that excitement surrounding the short- and long-term results of the RAVE Trial will begin to regress toward the mean over time. Rituximab, similar in efficacy and safety to standards of care in appropriate circumstances, now serves as another steadfast vine in the therapeutic jungle of ANCA vasculitis.

ACKNOWLEDGMENTS

The authors thank the patients with ANCA vasculitis and the other health care providers dedicated to their care at the University of North Carolina.

The authors are supported, in part, by National Institute of Diabetes and Digestive and Kidney Diseases Program Project Grant P01-DK058335-14.

DISCLOSURES

None.

REFERENCES

1. Kallenberg CG, Stegeman CA, Abdulahad WH, Heeringa P: Pathogenesis of ANCA-associated vasculitis: New possibilities for intervention. *Am J Kidney Dis* 62: 1176–1187, 2013
2. Falk RJ, Terrell RS, Charles LA, Jennette JC: Anti-neutrophil cytoplasmic autoantibodies induce neutrophils to degranulate and produce oxygen radicals in vitro. *Proc Natl Acad Sci U S A* 87: 4115–4119, 1990
3. Xiao H, Heeringa P, Hu P, Liu Z, Zhao M, Aratani Y, Maeda N, Falk RJ, Jennette JC: Antineutrophil cytoplasmic autoantibodies specific for myeloperoxidase cause glomerulonephritis and vasculitis in mice. *J Clin Invest* 110: 955–963, 2002
4. Stone JH, Merkel PA, Spiera R, Seo P, Langford CA, Hoffman GS, Kallenberg CG, St Clair EW, Turkiewicz A, T'chao NK, Webber L, Ding L, Sejismundo LP, Mieras K, Weitzkamp D, Ikle D, Seyfert-Margolis V, Mueller M, Brunetta P, Allen NB, Fervenza FC, Geetha D, Keogh KA, Kissin EY, Monach PA, Peikert T, Stegeman C, Ytterberg SR, Specks U; RAVE-ITN Research Group: Rituximab versus cyclophosphamide for ANCA-associated vasculitis. *N Engl J Med* 363: 221–232, 2010
5. Specks U, Merkel PA, Seo P, Spiera R, Langford CA, Hoffman GS, Kallenberg CG, St Clair EW, Fessler BJ, Ding L, Viviano L, T'chao NK, Phippard DJ, Asare AL, Lim N, Ikle D, Jepsen B, Brunetta P, Allen NB, Fervenza FC, Geetha D, Keogh K, Kissin EY, Monach PA, Peikert T, Stegeman C, Ytterberg SR, Mueller M, Sejismundo LP, Mieras K, Stone JH; RAVE-ITN Research Group: Efficacy of remission-induction regimens for ANCA-associated vasculitis. *N Engl J Med* 369: 417–427, 2013
6. Jones RB, Tervaert JW, Hauser T, Luqmani R, Morgan MD, Peh CA, Savage CO, Segelmark M, Tesar V, van Paassen P, Walsh D, Walsh M, Westman K, Jayne DR; European Vasculitis Study Group: Rituximab versus cyclophosphamide in ANCA-associated renal vasculitis. *N Engl J Med* 363: 211–220, 2010
7. Hogan SL, Nachman PH, Wilkman AS, Jennette JC, Falk RJ: Prognostic markers in patients with antineutrophil cytoplasmic autoantibody-associated microscopic polyangiitis and glomerulonephritis. *J Am Soc Nephrol* 7: 23–32, 1996
8. Jayne D, Rasmussen N, Andrassy K, Bacon P, Tervaert JW, Dadoniené J, Ekstrand A, Gaskin G, Gregorini G, de Groot K, Gross W, Hagen EC, Mirapeix E, Pettersson E, Siegert C, Sinico A, Tesar V, Westman K, Pusey C; European Vasculitis Study Group: A randomized trial of maintenance therapy for vasculitis associated with antineutrophil cytoplasmic autoantibodies. *N Engl J Med* 349: 36–44, 2003
9. Pagnoux C, Mahr A, Hamidou MA, Boffa JJ, Ruvard M, Ducroix JP, Kyndt X, Lifermann F, Papo T, Lambert M, Le Noach J, Khellaf M, Merrien D, Puéchal X, Vinzio S, Cohen P, Mouthon L, Cordier JF, Guillevin L; French Vasculitis Study Group: Azathioprine or methotrexate maintenance for ANCA-associated vasculitis. *N Engl J Med* 359: 2790–2803, 2008
10. Jayne DR, Gaskin G, Rasmussen N, Abramowicz D, Ferrario F, Guillevin L, Mirapeix E, Savage CO, Sinico RA, Stegeman CA, Westman KW, van der Woude FJ, de Lind van Wijngaarden RA, Pusey CD; European Vasculitis Study Group: Randomized trial of plasma exchange or high-dosage methylprednisolone as adjunctive therapy for severe renal vasculitis. *J Am Soc Nephrol* 18: 2180–2188, 2007
11. Walsh M, Casian A, Flossmann O, Westman K, Höglund P, Pusey C, Jayne DR; European Vasculitis Study Group (EUVAS): Long-term follow-up of patients with severe ANCA-associated vasculitis comparing plasma exchange to intravenous methylprednisolone treatment is unclear. *Kidney Int* 84: 397–402, 2013
12. Walsh M, Catapano F, Szpirt W, Thorlund K, Bruchfeld A, Guillevin L, Haubitz M, Merkel PA, Peh CA, Pusey C, Jayne D: Plasma exchange for renal vasculitis and idiopathic rapidly progressive glomerulonephritis: A meta-analysis. *Am J Kidney Dis* 57: 566–574, 2011
13. Smith RM, Jones RB, Guerry MJ, Laurino S, Catapano F, Chaudhry A, Smith KG, Jayne DR: Rituximab for remission maintenance in relapsing antineutrophil cytoplasmic antibody-associated vasculitis. *Arthritis Rheum* 64: 3760–3769, 2012
14. Pendergraft WF 3rd, Cortazar FB, Wenger J, Murphy AP, Rhee EP, Laliberte KA, Niles JL: Long-term maintenance therapy using rituximab-induced continuous B-cell depletion in patients with ANCA vasculitis. *Clin J Am Soc Nephrol* 9: 736–744, 2014
15. Geetha D, Specks U, Stone JH, Merkel PA, Seo P, Spiera R, Langford CA, Hoffman GS, Kallenberg CGM, St. Clair EW, Fessler BJ, Ding L, T'chao NK, Ikle D, Jepsen B, Brunetta P, Fervenza FC for the Rituximab for ANCA-Associated Vasculitis Immune Tolerance Network Research Group: Rituximab versus cyclophosphamide for ANCA-associated vasculitis with renal involvement. *J Am Soc Nephrol* 26: XXX–XXX, 2015